# Hepatoid Variant of Pancreatic Cancer: Insights from a Case and Literature Review

## Shounak Majumder<sup>1</sup>, Constantin A Dasanu<sup>2</sup>

<sup>1</sup>Department of Internal Medicine, University of Connecticut. Farmington, CT, USA. <sup>2</sup>Department of Hematology-Oncology, Saint Francis Medical Center. Hartford, CT, USA

#### ABSTRACT

**Context** "Hepatoid" cancer refers to an extrahepatic neoplasm with hepatocellular differentiation. The stomach is the most common site and pancreatic origin is distinctly uncommon. **Case report** We describe a patient with hepatoid pancreatic tumor who presented with inoperable metastatic disease. **Conclusion** Serum levels or tissue staining with alpha-fetoprotein (AFP) may not be a reliable tumor marker in these cases and an experienced pathologist and appropriate immunohistochemical staining are essential for early diagnosis. This report incorporates a comprehensive literature review outlining the clinical presentation, diagnostic difficulties, management and outcomes associated with this rare pathological entity.

#### **INTRODUCTION**

The term "hepatoid tumor" refers to a primary extrahepatic neoplasm that demonstrates either partial or complete histopathological resemblance to hepatocellular carcinoma [1]. Initially described in a patient with a primary gastric malignancy, this rare pathological entity was subsequently documented in lung, gastrointestinal and genitorurinary tract cancers [2]. Nonetheless, stomach remains the most common site involved with this neoplasm. Pancreatic hepatoid tumors are rare, with less than a dozen cases reported to date. We report herein a case of a metastatic hepatoid tumor of pancreas and discuss the inherent challenges associated with the diagnosis and management of this rare tumor.

#### **CASE REPORT**

A 60-year-old man presented in December 2011 with left upper quadrant pain, jaundice and nausea. Physical examination was remarkable for jaundice and moderate hepatomegaly. Computed tomography (CT) scan of abdomen demonstrated a

Received February 13<sup>th</sup>, 2013 – Accepted April 21<sup>st</sup>, 2013 **Key words** alpha-Fetoproteins; Carcinoma, Hepatocellular; Pancreatic Neoplasms **Correspondence** Shounak Majumder

Department of Internal Medicine; University of Connecticut; 263 Farmington Avenue; Farmington, CT 06030; USA Phone: +1-860.560.3862; Fax: +1-860.679.2562 E-mail: smajumder@resident.uchc.edu 5.8x6.0 cm mass in the head of the pancreas and multiple hypodense lesions in the right lobe of liver, the largest measuring 2.8 cm (Figure 1). A PET-CT scan showed hypermetabolic activity in the pancreatic mass, liver lesions and peri-pancreatic lymph nodes. Serum CA 19-9 was elevated at 373 U/mL (reference range: 0-37 U/mL), but alpha-fetoprotein (AFP) level was within normal range. Subsequently, he underwent an ultrasound-guided biopsy of the liver. Ten days later, he presented to his physicians' office with complaints of chills and lightheadedness, and was noted to have a blood pressure of 72/48 mmHg. At that juncture, he was diagnosed with septic shock and acute renal failure

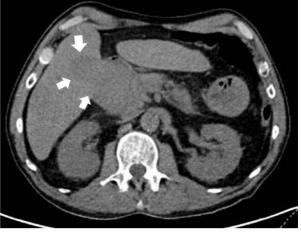

Figure 1. CT scan of abdomen showing a mass in the head of the pancreas (white arrows).

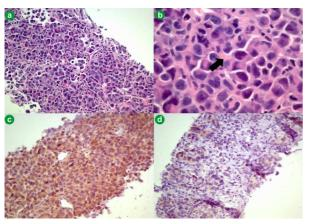

**Figure 2.** Liver biopsy demonstrating: **a.** poorly differentiated neoplasm; **b.** higher magnification of the poorly differentiated carcinoma demonstrating probable evidence of bile production by tumor cells (black arrow); **c.** positive staining with CAM 5.2; and **d.** focal weakly positive staining with hepar-1.

secondary to cholangitis. Endoscopic drainage was attempted but could not be performed due to duodenal infiltration by the mass. He then underwent percutaneous transhepatic biliary drainage, with a significant clinical improvement and resolution of the acute renal failure. The liver biopsy revealed a poorly differentiated malignant neoplasm with extensive focal necrosis (Figure 2). No definite histopathologic evidence of cirrhosis was identified in the non-neoplastic liver tissue of the sections examined. Immunohistochemical stains showed the tumor cells to be positive for CAM 5.2, vimentin and hepatocyte paraffin 1, and negative for AE1, AE3, CK7, CK20, alpha-fetoprotein, CD31, CEA, CA19.9, CDX2, HMB45, Melan A, and S100 (Figure 2). Histopathologic findings were initially felt to support a diagnosis of a poorly differentiated hepatocellular carcinoma. However, the clinical presentation with a locally invasive dominant pancreatic mass and innumerable small liver lesions in a non-cirrhotic liver, led to the diagnosis of metastatic hepatoid pancreatic cancer. The patient showed modest clinical improvement with biliary drainage and he received palliative chemotherapy with gemcitabine prior to the discharge from the hospital. An endoscopic ultrasound with biopsy of the pancreatic mass was planned. However, his general condition continued to decline over the next few months and he died in March 2012. An autopsy was not permitted by the family.

### DISCUSSION

The pathogenesis of hepatoid tumors is not completely understood. It has been commonly accepted that pancreas and liver share their embryologic origin from the foregut endoderm. This theory of common origin appears to be the most widely accepted explanation of the pathophysiologic basis of pancreatic hepatoid tumors. It is believed that activation of liver-specific genes during the process of carcinogenesis results in hepatocellular differentiation of the malignant pancreatic cancer cells.

A systematic English literature search revealed 13 prior reported cases of pancreatic hepatoid tumor (Table 1) [3, 4, 5, 6, 7, 8, 9, 10, 11, 12, 13, 14]. Clinical manifestations of these rare tumors vary ranging from incidentally detected abdominal masses to painless jaundice and weight loss. The presenting manifestation may be influenced by the primary differentiation of the pancreatic tumor. The median age at diagnosis is 52.5 years (range: 28-80 years), which is lower than the usual age distribution of pancreatic adenocarcinoma. There is a definite male preponderance (M:F ratio = 2:1), and the pancreatic head and body appear to be the most commonly affected sites. More than 70% of the previously reported cases described tumors sized greater than 5 cm at the time of initial diagnosis (range: 0.5-11 cm). Eight of the 14 cases (57%) had evidence of extra-pancreatic disease at presentation, with the liver being the commonest site of metastasis.

The diagnosis of hepatoid cancer is often difficult, given the lack of definite diagnostic criteria. The hepatoid neoplastic cells may appear as well-differentiated "hepatocyte-like" eosinophilic polyhedral cells with "sinusoid-like" endothelial lining and evidence of bile production or as haphazardly arranged poorly differentiated pleomorphic cells. In the latter scenario, histology is often non-diagnostic and immunohistochemistry plus clinical data are vital for making the diagnosis. Staining for AFP is a useful diagnostic test, and previous reports demonstrated positive staining with a wide variety of other immunohistochemical stains including carcinoembryonic antigen (CEA), epithelial membrane antigen, and albumin, cytokeratin (CAM 5.2). Tissue AFP staining was positive in 8/11 previously reported cases, and this may be seen in the absence of elevated serum AFP levels (Table 1). Neither serum AFP nor tissue AFP staining seems to have prognostic implications. The patient had a poorly differentiated tumor negative for CEA and AFP, but positive for CAM 5.2 and with histologic evidence of bile production by the tumor cells. Although hepar-1 positivity is more characteristic of a hepatocellular carcinoma, the histological findings combined with the clinical presentation of a dominant pancreatic mass with multiple small intrahepatic lesions led to the diagnosis of metastatic hepatoid tumor of pancreas. A pancreatic biopsy would have been ideal but could not be performed due to the patient's rapid clinical deterioration.

Based on available evidence, the six-month and one-year mortality for hepatoid cancer are 36%

(5/14) and 43% (6/14), respectively, which highlights the aggressive nature of this tumor (Table 1). Regretfully, long-term follow up data are not available in most identified literature cases. Lack of larger registry based data makes it difficult to formulate an effective management plan in these patients. Various chemotherapeutic regimens have been tried, but with little success. A recently published report describes a meaningful response to sorafenib, an oral multi-kinase inhibitor approved for hepatocellular carcinoma [12], but more clinical experience is required before any conclusions can be reached. In view of the fact that both hepatic and pancreatic carcinomas are not very responsive to chemotherapy, early diagnosis and radical surgery may provide the best opportunity for long-term cancer-free survival.

To conclude, very little is known about the hepatoid variant of pancreatic cancer and, in the

 Table 1. Clinical and pathological characteristics and summary of management and outcome in previously reported cases of "hepatoid" pancreatic cancer.

Author	Age	Sex	Clinical presentation	LocationDiameterAlpha-				Primary	Metastatic	Treatment	Outcome
					(max)	Serum	Tissue staining	differentiation	disease at diagnosis		
Hruban <i>et al.</i> 1987 [3]	53	F	Abdominal distention, polyarthritis, subcutaneous nodules	Tail	1 cm	Normal	Negative	Pancreatic acinar cell carcinoma	Liver	Chemotherapy: adriamycin, 5-FU	Died 3 months
Paner <i>et al</i> . 1999 [4]	57	М	Nausea, vomiting diarrhea, weight loss, skin rash	,Body, tail	6 cm	Normal	Positive	Malignant glucagonoma	Liver	Distal pancreatectomy Chemotherapy	Died 101 months
Paner <i>et al.</i> 1999 [4]	28	М	Abdominal pain, back pain	Diffuse	8 cm	Normal	Positive	Pancreatic ductal cell carcinoma	Gastric, ileal and colonic serosa	Debulking surgery Chemotherapy	Died 14 months
Tanno <i>et al.</i> 1999 [5]	65	F	Abdominal pain, back pain	Body, tail	6 cm	Elevated	Positive	Metastatic adenocarcinom a	Lymph node	Palliative	Died 6 months
Yano <i>et al</i> . 1999 [6]	57	М	Abdominal pain, vomiting, fever	Head	9 cm	Elevated	Positive	Hepatocellular carcinoma	None	Pancreatico- duodenectomy	Died 3 months
Hughes <i>et al</i> . 2004 [7]	51	М	Gastrointestinal bleed	Body	6 cm	Normal	Negative	Hepatocellular carcinoma	None	Distal pancreatectomy	Alive 14 months
Shih <i>et al.</i> 2006 [8]	32	М	Abdominal mass	Tail	7 cm	Normal	Negative	Hepatocellular carcinoma	None	Distal pancreatectomy	Alive 18 months
Matsueda <i>et</i> <i>al.</i> 2006 [9]	49	F	Incidentally detected pancreatic mass	Diffuse	NA	Elevated	Positive	Hepatocellular carcinoma	None	Total pancreatectomy Chemotherapy: gemcitabine	Alive 48 months
Liu <i>et al</i> . 2007 [10]	80	М	Nausea, vomiting diarrhea, weight loss		5 cm	Normal	Negative	Hepatocellular carcinoma	None	Tumor resection	Alive 8 months
Hameed <i>et al.</i> 2007 [11]	41	F	Jaundice	Head	4.6 cm	Elevated	Positive	Pancreatic NET	Liver	Pancreatico- duodenectomy	Died 27 months
										Chemotherapy: irinotecan, cisplatin	
										TACE	
Petrelli <i>et al.</i> 2012 [12]	37	М	Abdominal mass	Body	11 cm	Normal	Not available	•	Liver, lymph node, lung	Chemotherapy: sorafenib	Died 12 months
Huang <i>et al</i> . 2012 [13]	52	М	Abdominal pain	Head	0.5 cm	Not available		Hepatocellular carcinoma	None	Pylorus- preserving	Alive 15 months
								Co-existing ampullary NET		pancreatico- duodenectomy	
Kai <i>et al</i> . 2012 [14]	79	F	Incidentally detected pancreatic mass	Distal pancreas	7 cm	Not available	Positive			Distal pancreatectomy and splenectomy	Died 2 months
Our patient 2012	60	М	Jaundice, nausea	Head	6 cm	Normal	Negative	Hepatocellular carcinoma	Liver	Chemotherapy gemcitabine	Died 3 months

NET: neuroendocrine tumor; TACE: trans-arterial chemoembolization

absence of a standardized management approach, prognosis is grave. There is a need for increasing awareness about this rare variant of pancreatic cancer among pathologists, gastroenterologists and oncologists. It is often difficult to differentiate this unusual variant from metastatic hepatocellular cancer and clinical presentation, imaging and immunohistochemistry are essential diagnostic aids. As AFP may not be a reliable tumor marker in these cases, a well-informed pathologist and appropriate staining are essential for early diagnosis. Given the dismal outcome with traditional chemotherapy, the palliative role of other modalities such as newer agents, transarterial chemoembolization (TACE), cyber-knife and radiofrequency ablation is certainly worth exploring.

**Conflict of interest** The authors do not have any conflict of interest or financial disclosures

#### References

1. Ishikura H, Fukasawa Y, Ogasawara K, *et al*.An AFP-producing gastric carcinoma with feature of hepatic differentiation: a case report. Cancer 1985;56:840-8

2. Metzgeroth G, Ströbel P, Baumbusch T, Reiter A, Hastka J. Hepatoid adenocarcinoma - review of the literature illustrated by a rare case originating in the peritoneal cavity. Onkologie. 2010;33:263-9.

3. Hruban RH, Molina JM, Reddy MN, *et al.* A neoplasm with pancreatic and hepatocellular differentiation presenting with subcutaneous fat necrosis.Am J Clin Pathol. 1987;88:639-45

4. Paner GP, Thompson KS, Reyes CV. Hepatoid carcinoma of the pancreas. Cancer. 2000;88:1582-9

5. Tanno S, Obara T, Fujii T, *et al*. Alpha-Fetoprotein-producing adenocarcinoma of the pancreas presenting focal hepatoid differentiation. Int J Pancreatol. 1999;26:43-7.

6. Yano T, Ishikura H, Wada T, *et al*. Hepatoid adenocarcinoma of the pancreas. Histopathology. 1999;35:90-2

7. Hughes K, Kelty S, Martin R. Hepatoid carcinoma of the pancreas. Am Surg. 2004;70:1030-3

8. Shih NN, Tsung JS, Yang AH, *et al.* A unique pancreatic tumor with exclusive hepatocytic differentiation. Ann Clin Lab Sci. 2006 Spring;36:216-21

9. Matsueda K, Yamamoto H, Yoshida Y, *et al*. Hepatoid carcinoma of the pancreas producing protein induced by vitamin K absence or antagonist II (PIVKA-II) and alpha-fetoprotein (AFP). J Gastroenterol. 2006;41:1011-9

10. Liu CZ, Hu SY, Wang L, *et al*. Hepatoid carcinoma of the pancreas: a case report. Chin Med J (Engl). 2007;120:1850-2

11. Hameed O, Xu H, Saddeghi S, *et al*. Hepatoid carcinoma of the pancreas: a case report and literature review of a heterogeneous group of tumors. Am J Surg Pathol. 2007;31:146-52

12. Petrelli F, Ghilardi M, Colombo S, *et al*. A rare case of metastatic pancreatic hepatoid carcinoma treated with sorafenib. J Gastrointest Cancer. 2012;43:97-102

13. Huang SC, Chang HC, Yeh TS, Ng KF, Chen TC. Hepatoid microcarcinoma of the pancreas: a case report and review of the literature. Chang Gung Med J. 2012;35:285-91.

14. Kai K, Nakamura J, Ide T, *et al.* Hepatoid carcinoma of the pancreas penetrating into the gastric cavity: a case report and literature review. Pathol Int. 2012;62:485-90.